IV/1 Typisches Feer-Syndrom
("Rotkäppchen") im Kleinhirn-
Außenrand und Stammhirn





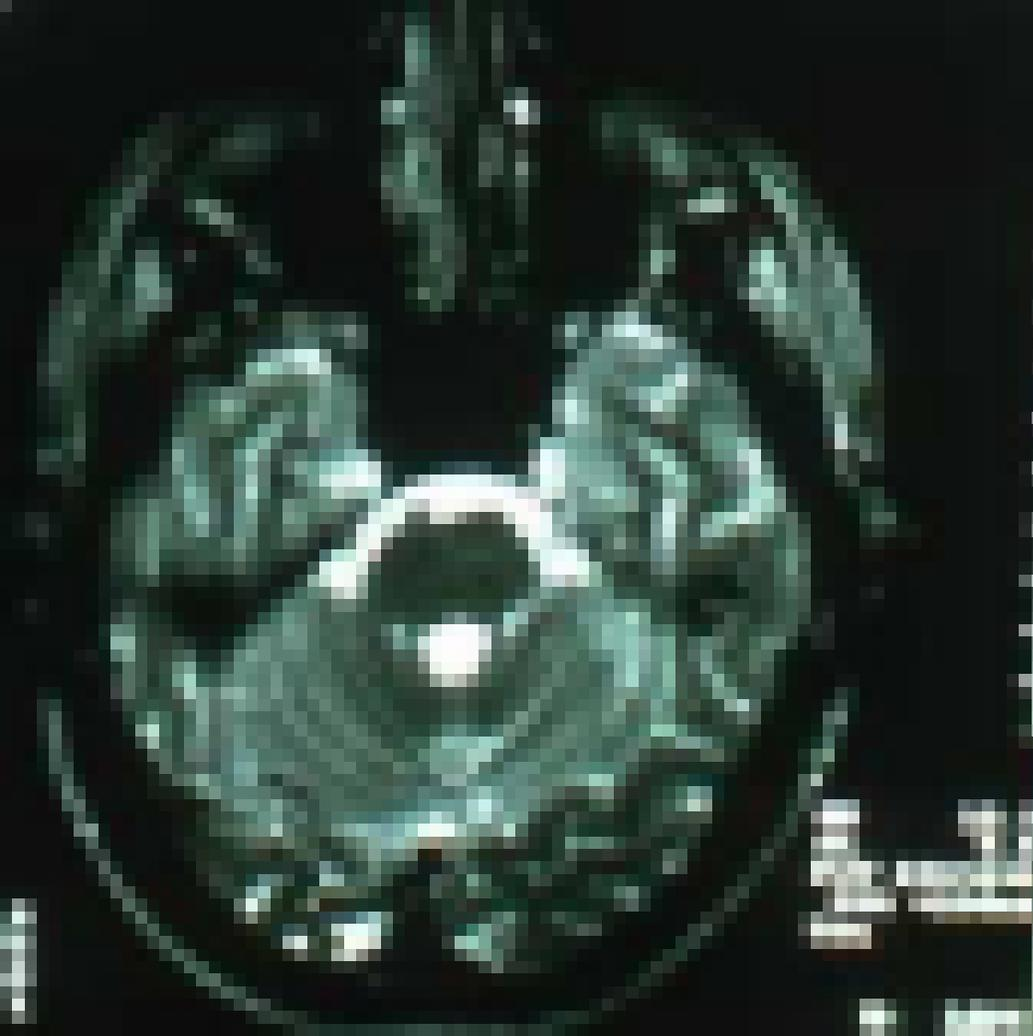

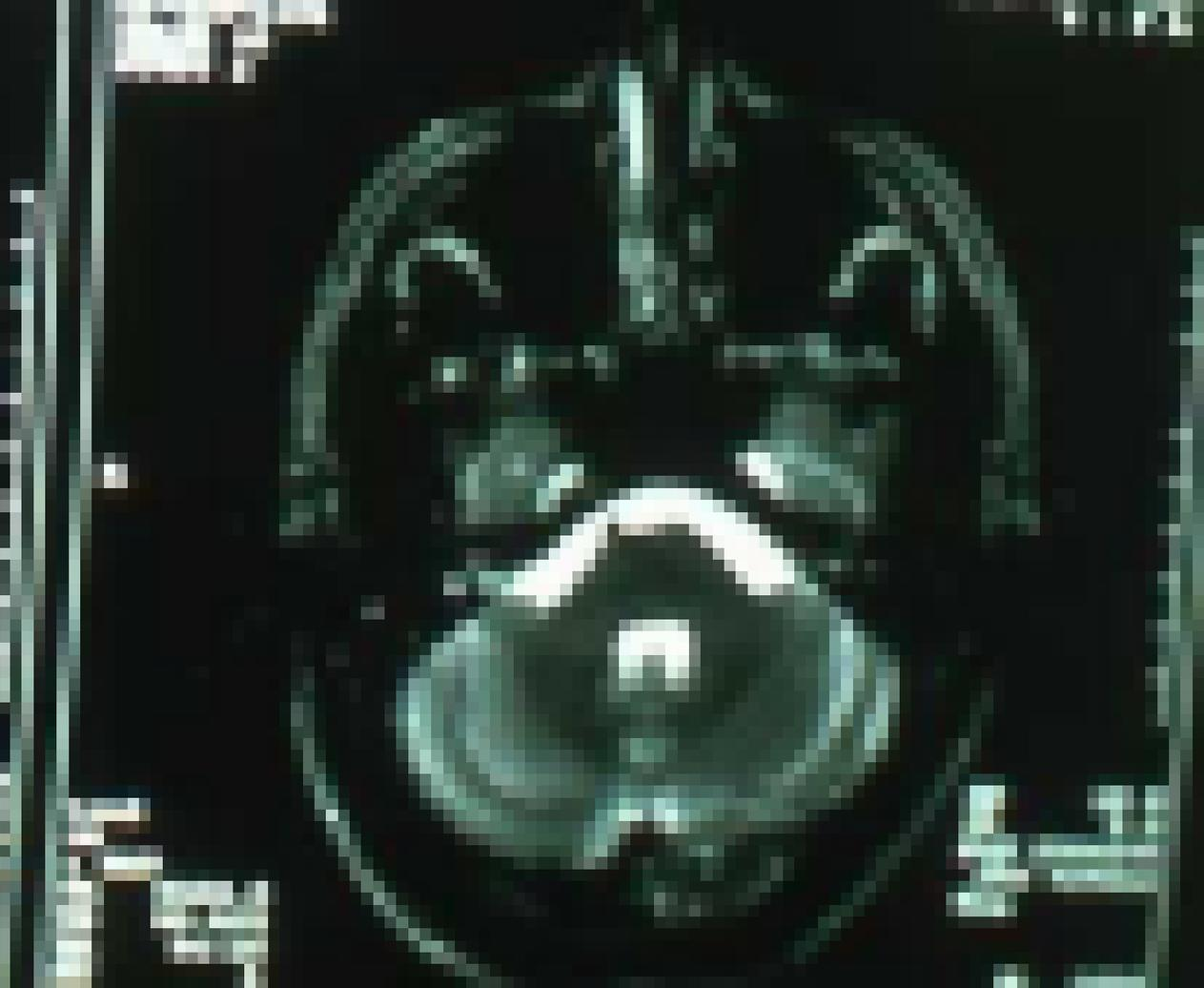

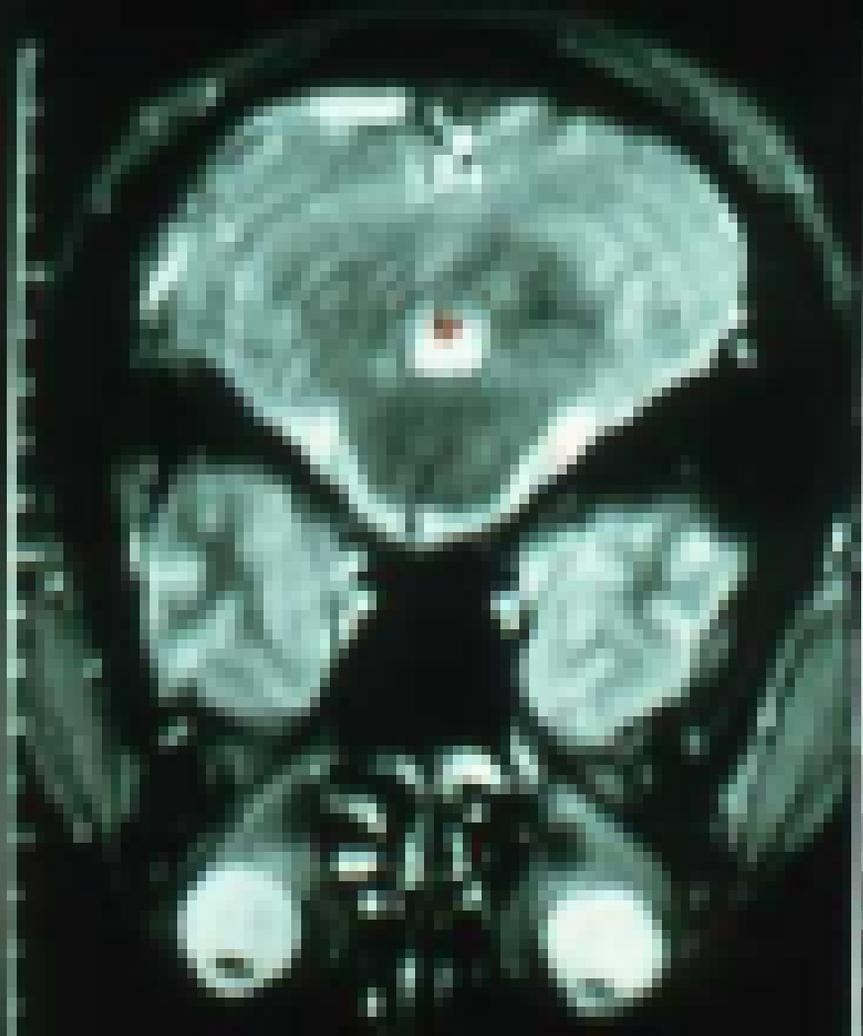

Handwritten text in red ink, possibly a signature or name, located on the left side of the image.